

# A case of transient diabetes mellitus in a dog managed by ovariohysterectomy

YeSeul Jeon, Hyeona Bae, DoHyeon Yu\*

*College of Veterinary Medicine, Gyeongsang National University, Jinju 52828, Korea*



Received: Jun 21, 2023  
Revised: Jun 29, 2023  
Accepted: Jul 2, 2023

## \*Corresponding author

DoHyeon Yu  
College of Veterinary Medicine,  
Gyeongsang National University, Jinju  
52828, Korea  
Tel: +82-55-772-2368  
E-mail: yudh@gnu.ac.kr

Copyright © 2023 Research Institute of Veterinary Medicine, Chungbuk National University. This is an Open Access article distributed under the terms of the Creative Commons Attribution Non-Commercial License (<http://creativecommons.org/licenses/by-nc/4.0/>) which permits unrestricted non-commercial use, distribution, and reproduction in any medium, provided the original work is properly cited.

## ORCID

YeSeul Jeon  
<https://orcid.org/0000-0003-3065-4729>  
Hyeona Bae  
<https://orcid.org/0000-0002-2888-5782>  
DoHyeon Yu  
<https://orcid.org/0000-0001-7645-6926>

## Conflict of Interest

No potential conflict of interest relevant to this article was reported.

## Acknowledgements

This research was supported by Basic Science Research Program through the National Research Foundation of Korea (NRF) funded by the Ministry of Science, ICT & Future Planning (2020R1C1C1008675).

## Ethics Approval

Not applicable.

## Abstract

A 12-year-old intact female Schnauzer was referred for the evaluation of poorly controlled diabetes mellitus: despite insulin therapy, blood glucose concentration was consistently high, indicating a decreased insulin sensitivity. Laboratory analyses revealed persistent hyperglycemia, glucosuria, and ketonuria. Diagnostic approaches were performed to identify concurrent disorders that can cause insulin resistance. The dog was found to have concurrent hyperadrenocorticism, hyperlipidemia, pancreatitis, and vaginal cytology indicating diestrus in the estrus cycle. Trilostane administration for hyperadrenocorticism improved the insulin response; however, the dog remained hyperglycemic. Eventually, the dog showed complete remission without insulin administration 1 week after the ovariohysterectomy. The dog remained in remission for approximately 4 months, but eventually relapsed and the condition was permanent. Diestrus in intact females and hyperadrenocorticism are known to be the two main causes of insulin resistance in dogs. After the management of these conditions, the dog achieved diabetes remission, which rarely achieves in dogs. In cases of insulin resistance, such as hormonal imbalances or inflammatory conditions, remission can be achieved by addressing the underlying cause. Hence, it is important to assess the presence of comorbidities associated with insulin resistance in dogs with poorly controlled diabetes mellitus and to treat each condition as soon as possible.

**Keywords:** diabetes mellitus; insulin resistance; adrenocortical hyperfunction; diestrus; pancreatitis

## INTRODUCTION

Canine diabetes mellitus (DM) can be classified as insulin deficiency diabetes (IDD), resulting from a congenital deficiency or acquired loss of pancreatic beta ( $\beta$ ) cells, or insulin resistance diabetes, resulting from concurrent insulin-antagonistic conditions [1, 2]. Canine DM is usually IDD, meaning that the loss of  $\beta$ -cells function is irreversible and requires lifelong insulin administration [1]. In dogs, unlike humans and cats, where obesity-induced insulin resistance diabetes is common, remission of diabetes is very rare; however, it can be achieved by resolving the underlying causes, such as estrus, pregnancy, hyperadrenocorticism (HAC), or administration of glucocorticoids [1, 3, 4].

Previous studies have reported cases of transient diabetes associated with insulin-resistance dogs. Hormone imbalance and inflammatory cytokines play major roles in the development of

insulin resistance [5, 6]. Herein, we report a rare case of transient DM induced by cortisol and progesterone in a Schnauzer dog.

## CASE REPORT

A 12-year-old intact female Schnauzer presented with polyuria, polydipsia, and lethargy at a local veterinary clinic. The biochemical analysis revealed remarkable hyperglycemia; however, the dog was non-responsive to insulin (Neutral Protamine Hagedorn insulin, 0.4 IU/kg, subcutaneous [SC], twice a day) for 2 weeks: blood glucose concentration was 473 mg/dL (reference range [RR], 70–143 mg/dL), indicating a decreased insulin sensitivity. After referral to the veterinary medical teaching hospital, tachypnea (respiratory rate, 40 breaths/min), systemic hypertension (Doppler blood pressure, 144 mmHg), and abdominal pain were observed. The abdomen was distended with a potbelly appearance, and comedones were observed on the dorsal trunk. The owner noticed that the last estrus cycle occurred nine months ago, and multiple mammary masses were observed 3 years ago.

Laboratory screening tests included complete blood count, biochemical analysis, urinalysis, and abdominal ultrasonography. Complete blood cell count revealed non-regenerative moderate anemia (packed cell volume, 28%; RR, 36%–55%), monocytosis (monocyte count,  $2.25 \times 10^3/\mu\text{L}$ ; RR,  $0.16\text{--}1.12 \times 10^3/\mu\text{L}$ ), and thrombocytosis (platelet count,  $1,360 \times 10^3/\mu\text{L}$ ; RR,  $148\text{--}484 \times 10^3/\mu\text{L}$ ). Abnormalities in the biochemical profile included increased levels of alkaline phosphatase (ALP, 304 IU/L; RR, 23–212 IU/L), hyperglycemia (459 mg/dL; RR, 70–143 mg/dL), elevated fructosamine (423  $\mu\text{mol/L}$ ; RR, 177–314  $\mu\text{mol/L}$ ), hyperglobulinemia (4.6 g/dL; RR, 2.5–4.5 g/dL), hypercholesterolemia (358 mg/dL; RR, 110–320 mg/dL), and hypertriglyceridemia (271 mg/dL; RR, 10–100 mg/dL). Blood  $\beta$ -hydroxybutyrate measured with a portable ketone monitor (FreeStyle Optium, Abbott, Chicago, IL, USA) was elevated (4.7 mmol/L; RR < 0.6 mmol/L), but metabolic acidosis was not observed (pH 7.38; RR, 7.35–7.45). Urinalysis revealed a urine-specific gravity of 1.034, glycosuria (> 100 mg/dL), ketonuria (150 mg/dL), and a pH of 5.0 (RR, 6.0–7.5). Persistent hyperglycemia with ketosis was obvious, but abdominal pain, stress leukogram, and increased ALP indicated that the dog might have concurrent HAC or pancreatitis. The estrous cycle was also included in the differential diagnosis of insulin resistance.

To determine the presence of insulin resistance, a low-dose dexamethasone stimulation test (LDDST), canine pancreatic lipase immunoreactivity assay (SNAP cPL; IDEXX Laboratories, Westbrook, ME, USA), and vaginal smear cytology were performed. Cortisol levels at 4 and 8 h after LDDST were above the laboratory cutoff (> 1.5  $\mu\text{g/dL}$ ; IDEXX Laboratories), thus establishing a diagnosis of HAC. Pancreatitis was confirmed based on abnormal SNAP cPL test results. A vaginal smear indicated diestrus with predominantly intermediate epithelial cells and several leukocytes (Fig. 1). Additional abdominal ultrasonography revealed hyperechoic changes in the hepatic parenchyma and bilateral enlargement of the adrenal glands.

Considering a possible insulin resistance, blood glucose levels were monitored using a flash glucose monitoring system (FGMS; FreeStyle Libre, Abbott Diabetes Care, Alameda, CA,

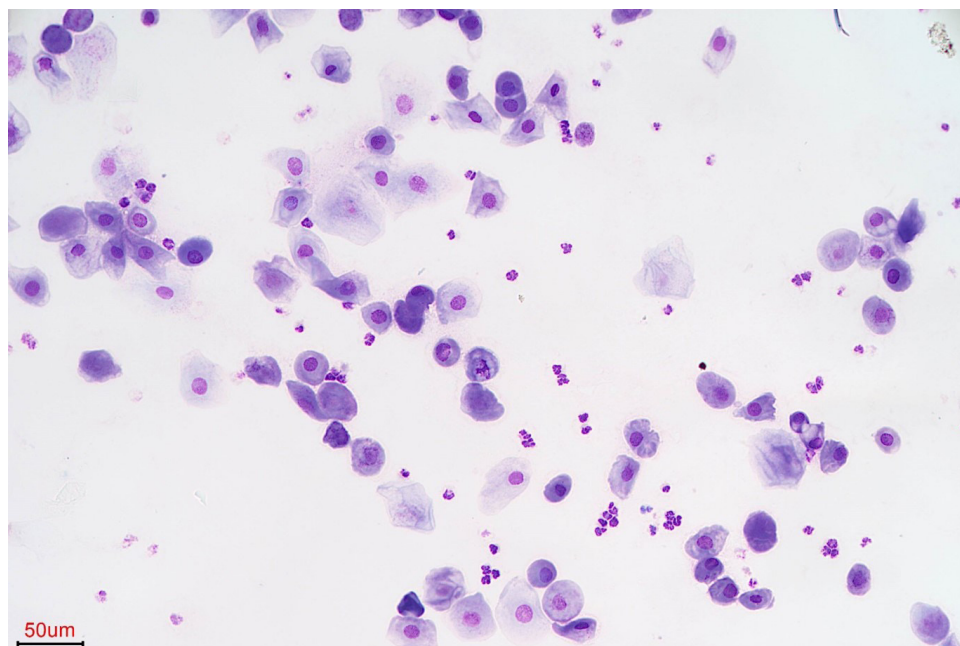

**Fig. 1. Cytology of the vaginal smear of the dog.** Intermediate epithelial cells predominate, and numerous neutrophils are observed. These findings indicated that the dog was in diestrus (Diff-Quik stain, Bar = 50  $\mu$ m).

USA) for 2 weeks; insulin therapy was initiated using detemir (0.1 IU/kg, SC, twice a day). Despite insulin administration, the blood glucose level remained consistently high, more than 400 mg/dL (RR, 70–143 mg/dL) during 7 days after initiating the treatment (Fig. 2A). Starting on day 7, the dog was administered trilostane (1 mg/kg every 12 h) for treating HAC. On day 14, attaining control of HAC, blood glucose level gradually declined to a nadir of less than 200 mg/dL (RR, 70–143 mg/dL; Fig. 2B), and ketosis had improved ( $\beta$ -hydroxybutyrate, 2.1 mmol/L; RR < 0.6 mmol/L). However, the glycemic control remained poor, with the highest glucose concentration being above 500 mg/dL and a short duration of the insulin effect. Eventually, the dog underwent ovariohysterectomy (OHE) and complete mastectomy to improve insulin sensitivity. One week after surgery, the blood glucose level (mean blood glucose < 85 mg/dL) was controlled and insulin therapy was discontinued (Fig. 2C). One month later, the blood glucose curve was well-controlled, with a mean blood glucose level of 120 mg/dL (RR, 70–143 mg/dL; Fig. 3), and no glucosuria was observed. The dog remained in remission for approximately 4 months, but eventually the clinical signs of polyuria and polydipsia were relapsed. To determine the main cause of diabetes recurrence, biochemical analysis, serum progesterone concentration, adrenocorticotrophic hormone stimulation test (ACTHST), canine pancreatic lipase immunoreactivity assay (Spec cPL; IDEXX Laboratories), and abdominal ultrasonography were performed. The progesterone concentration was less than 0.2 ng/mL, and the dog was considered to be in anestrus (laboratory cutoff for anestrus < 1.0 ng/mL; IDEXX Laboratories). Post-ACTHST serum cortisol concentration was 3.8  $\mu$ g/dL (RR, 1.5–6.0  $\mu$ g/dL) indicating that HAC was being well controlled. Biochemical analysis revealed hypercholesterolemia (338 mg/dL; RR, 110–320 mg/dL), hypertriglyceridemia (> 375 mg/dL; RR, 10–100 mg/dL), and elevated Spec cPL (253  $\mu$ g/dL; RR, 0–200  $\mu$ g/dL). Compared with prior

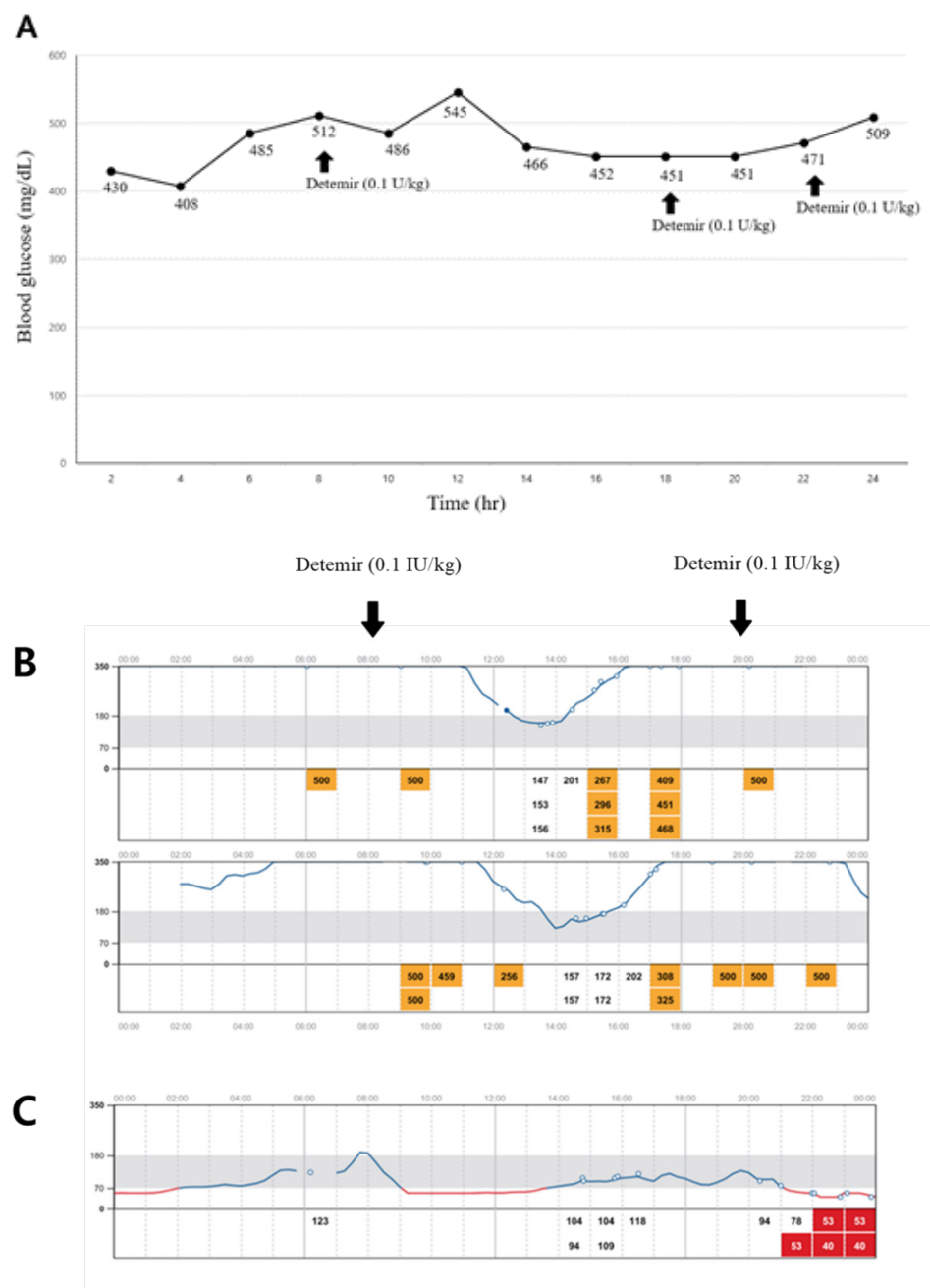

**Fig. 2.** Blood glucose curves of the dog for 24 h (A) were manually measured with an Alpha-Trak portable blood glucose meter (Abbott Animal Health, Maidenhead, UK) on day 5 (B), and (C) were created by the software provided by the manufacturer of the continuous glucose measurement device “FreeStyle Libre.” Since the initial presentation, insulin therapy was initiated using detemir (0.1 IU/kg, subcutaneous, twice a day). However, it did not show any efficacy. The blood glucose level was consistently high, averaging more than 400 mg/dL (reference range [RR], 70–143 mg/dL) (A). Blood glucose curve following trilostane treatment. On day 14, after attaining control of hyperadrenocorticism, blood glucose levels gradually declined with a nadir of less than 200 mg/dL, which represents a decrease in insulin resistance (B). Blood glucose curve 1 week after ovariectomy. After having a hypoglycemic event, insulin therapy was discontinued (C). Values highlighted with a yellow background indicate time points when the sensor was scanned with the reading device. Hypoglycemic values are highlighted automatically with a red background.

findings, diagnostic imaging revealed hyperechoic changes in the pancreatic parenchyma. Hence, we assumed that the progression of pancreatitis associated with persistent hyperlipid-

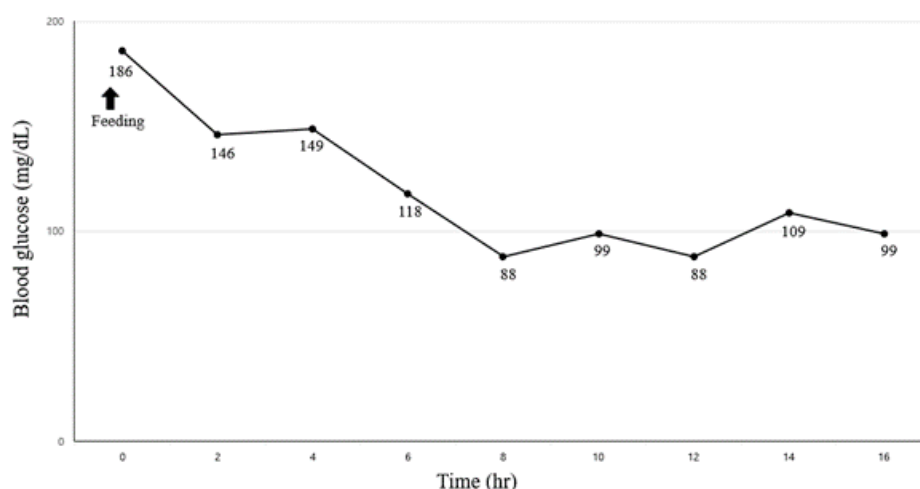

**Fig. 3. Blood glucose concentration of the dog after discontinuing insulin treatment.** The blood glucose curve was well controlled with a mean blood glucose level of 120 mg/dL (RR, 70–143 mg/dL) without insulin administration. RR, reference range.

emia was a direct cause of diabetes recurrence and that the condition was permanent. The dog was well-responsive to insulin injection, and well-managed at present.

## DISCUSSION

In this case report, a dog developed diabetic ketosis due to insulin resistance, which was remitted by diagnosing the cause of insulin resistance using an FGMS and eliminating each underlying condition appropriately. The dog presented with persistent hyperglycemia, which could not be controlled with the therapeutic dosage of insulin. Based on the findings of a vaginal smear, the dog was considered to be in diestrus. Diestrus in intact females and HAC are the two main causes of insulin resistance in dogs [7], and after the management of HAC and OHE, the dog achieved diabetes remission. Cases of diabetes remission after eliminating the causes of insulin resistance indicate that  $\beta$ -cells are not completely impaired and, therefore, normal glucose levels can be maintained [6].

During the estrous cycle, a normal female dog, regardless of pregnancy, maintains a diestrus in which progesterone is released. In dogs, progesterone stimulates increased secretion of growth hormone (GH) by the mammary glands, and both hormones can decrease tissue sensitivity to insulin [5, 6, 8]. Previous studies have analyzed fat cell cultures and demonstrated that progesterone inhibits the binding of insulin to the insulin receptor, and also that GH modulates insulin sensitivity through several intracellular mechanisms [9, 10]. Several studies have reported on female dogs that develop diabetes shortly after estrus [11, 12]. Although progesterone-mediated insulin resistance is well characterized, case reports correlating canine diabetes with diestrus, mainly regarding its remission after spaying, are scarce [6, 13]. Recently, a study reported a relationship between diestrus, gestation, and diabetes in 63 Elkhounds diagnosed with diabetes and a high incidence of diabetes in dogs with late estrus and pregnan-

cy [5]. In addition, a retrospective study investigated the remission rate of canine DM after the resolution of complications associated with ovarian activity; of 117 female dogs diagnosed with canine DM, six achieved remission: five after OHE, and one at the end of diestrus [6]. According to these studies, the chance of remission increases when OHE is performed as soon as possible following the development and diagnosis of DM; in this case, OHE was performed within 2 weeks of diagnosis, and remission was achieved [1, 5, 6].

HAC may also be a risk factor for diabetes. Glucocorticoids antagonize the effects of insulin, inducing a sustained increase in blood glucose levels, and in the most severe cases, the development of DM [3, 4, 14, 15]. When analyzing the risk of developing DM in dogs with HAC, those with fasting blood glucose levels > 100 mg/dL, dyslipidemia (either high triglyceride levels > 250 mg/dL, or hypercholesterolemia > 350 mg/dL) and intact females are more likely to develop diabetes; in this case, the dog met all of the above criteria at the initial diagnosis [14]. After the dog was started on trilostane to manage the HAC, the need for insulin decreased. However, this was not considered to play a major role in DM remission. Diabetes remission following resolution of HAC has not been reported in dogs, and in humans with both diabetes and HAC, resolution of HAC is not associated with diabetes remission [15].

In addition to hormones, several other factors can contribute to the development of DM in dogs, including inflammation, hyperlipidemia, overweight, lack of physical activity, and an unbalanced diet [1, 6, 16]. Hyperlipidemia and pancreatitis, common concurrent conditions associated with diabetes, were observed at the time of diagnosis. Miniature Schnauzer dogs are predisposed to primary hyperlipidemia, which increases the risk of pancreatitis [17–19]. In a recent study, almost 30% of Miniature Schnauzers with primary hypertriglyceridemia showed evidence of insulin resistance, as determined by serum insulin concentration [19]. Pancreatitis is also closely related to diabetes, and it has been proposed that pancreatitis may lead to DM via “bystander”  $\beta$ -cell damage, resulting in the release of protein antigens usually “hidden” from the immune system, and initiation of  $\beta$ -cell autoreactivity [20]. In this dog, diabetes remission was achieved after OHE; however, it permanently relapsed 4 months later. It is assumed that the  $\beta$ -cells were still functional at the time of surgery, but irreversible  $\beta$ -cells damage had occurred due to progressive pancreatic atrophy, gradually leading to insulin-deficient DM. Even after relapse, the dog had erratic glycemic control and the insulin requirements fluctuated constantly, which was thought to be caused by decreased insulin sensitivity resulting from pancreatitis and hyperlipidemia.

This case had some limitations due to the inability to measure blood progesterone and C-peptide levels at the first visit to demonstrate diestrus and the subsequent development of insulin-resistant diabetes. Here, we highlight the importance of accurately diagnosing and managing comorbidities in dogs with suspected insulin resistance.

## REFERENCES

1. Nelson RW. Canine diabetes mellitus. In: Feldman EC, Nelson RW, Reusch CE, Scott-Moncrieff JCR (eds.). *Canine and feline endocrinology*. 4th ed. St. Louis: Elsevier; 2014. p. 213-



- 253.
2. Catchpole B, Ristic JM, Fleeman LM, Davison LJ. Canine diabetes mellitus: can old dogs teach us new tricks? *Diabetologia* 2005;48:1948-1956.
3. Edwards DF. Transient diabetes mellitus and ketoacidosis in a dog. *J Am Vet Med Assoc* 1982;180:68-70.
4. Campbell KL, Latimer KS. Transient diabetes mellitus associated with prednisone therapy in a dog. *J Am Vet Med Assoc* 1984;185:299-301.
5. Fall T, Hedhammar Å, Wallberg A, Fall N, Ahlgren KM, Hamlin HH, Lindblad-Toh K, Andersson G, Kämpe O. Diabetes mellitus in elkhounds is associated with diestrus and pregnancy. *J Vet Intern Med* 2010;24:1322-1328.
6. Pöppel AG, Mottin TS, González FHD. Diabetes mellitus remission after resolution of inflammatory and progesterone-related conditions in bitches. *Res Vet Sci* 2013;94:471-473.
7. Fleeman L, Barrett R. Cushing's syndrome and other causes of insulin resistance in dogs. *Vet Clin North Am Small Anim Pract* 2023;53:711-730.
8. Hess RS, Ilan I. Renal abscess in a dog with transient diabetes mellitus. *J Small Anim Pract* 2003;44:13-16.
9. Ryan EA, Enns L. Role of gestational hormones in the induction of insulin resistance. *J Clin Endocrinol Metab* 1988;67:341-347.
10. Dominici FP, Argentino DP, Muñoz MC, Miquet JG, Sotelo AI, Turyn D. Influence of the crosstalk between growth hormone and insulin signalling on the modulation of insulin sensitivity. *Growth Horm IGF Res* 2005;15:324-336.
11. Campbell EA. The treatment and control of diabetes in the dog. *Aust Vet J* 1958;34:222-224.
12. Wilkinson JS. Spontaneous diabetes mellitus. *Vet Rec* 1960;72:548-554.
13. Yoon WK, Suh SI, Hyun C. Gestational diabetes in a Yorkshire terrier dog. *J Vet Clin* 2015;32:180-182.
14. Miceli DD, Pignataro OP, Castillo VA. Concurrent hyperadrenocorticism and diabetes mellitus in dogs. *Res Vet Sci* 2017;115:425-431.
15. Londero TM, da Silva Moreira AM, Garcia SP, Costenaro F, Goemann IM, da Fonseca Cipriani G, Viecceli C, da Costa Rodrigues T, Czepielewski MA. Is cushing's syndrome remission associated with diabetes regression? Analysis of a retrospective cohort of 108 patients with cushing's disease. *Diabetol Metab Syndr* 2015;7:A106.
16. Klinkenberg H, Sallander MH, Hedhammar A. Feeding, exercise, and weight identified as risk factors in canine diabetes mellitus. *J Nutr* 2006;136:1985S-1987S.
17. Mori N, Lee P, Muranaka S, Sagara F, Takemitsu H, Nishiyama Y, Yamamoto I, Yagishita M, Arai T. Predisposition for primary hyperlipidemia in Miniature Schnauzers and Shetland sheepdogs as compared to other canine breeds. *Res Vet Sci* 2010;88:394-399.
18. Furrow E, Lees GE, Brown CA, Cianciolo RE. Glomerular lesions in proteinuric Miniature Schnauzer dogs. *Vet Pathol* 2017;54:484-489.
19. Xenoulis PG, Steiner JM. Canine hyperlipidaemia. *J Small Anim Pract* 2015;56:595-605.
20. Davison LJ. Diabetes mellitus and pancreatitis – cause or effect? *J Small Anim Pract* 2015;56:50-59.